

Pneumothorax

Learning Objectives:

1. Differentiate between primary and secondary spontaneous pneumothorax, including epidemiology, pathophysiology, typical clinical presentation, and risk of recurrence for each.
2. Be familiar with the treatment options for lung reexpansion and prevention of recurrences for patients with spontaneous pneumothorax, .
3. Know the common causes for secondary spontaneous pneumothorax

Required Reading:

Sahn SA, Heffner JE. Spontaneous Pneumothorax. NEJM 2000;342:868.

For Additional Study:

Baumann MH, Strange C, Heffner JE et al. Management of Spontaneous Pneumothorax: An American College of Chest Physicians Delphi Consensus Statement. Chest 2001;119:590.

Weissberg D, Refaely Y, Pneumothorax: experience with 1,199 patients. CHEST 2000;117:1279-1285.

~~Related MKSAP Questions: 48, 74~~



Review Article

Primary Care

SPONTANEOUS PNEUMOTHORAX

STEVEN A. SAHN, M.D., AND JOHN E. HEFFNER, M.D.

PNEUMOTHORAX is classified as spontaneous (not caused by trauma or any obvious precipitating factor), traumatic, or iatrogenic (Table 1). Primary spontaneous pneumothorax occurs in persons without clinically apparent lung disease; secondary spontaneous pneumothorax is a complication of preexisting lung disease. Iatrogenic pneumothorax results from a complication of a diagnostic or therapeutic intervention. Traumatic pneumothorax is caused by penetrating or blunt trauma to the chest, with air entering the pleural space directly through the chest wall; visceral pleural penetration; or alveolar rupture due to sudden compression of the chest. In this review we focus on spontaneous pneumothorax.

PRIMARY SPONTANEOUS PNEUMOTHORAX

Epidemiology

Primary spontaneous pneumothorax has an estimated incidence of between 7.4 cases (age-adjusted incidence) and 18 cases per 100,000 population per year among men and between 1.2 cases (age-adjusted incidence) and 6 cases per 100,000 population per year among women.^{1,2} It typically occurs in tall, thin boys and men between the ages of 10 and 30 years and rarely occurs in persons over the age of 40.³ Smoking cigarettes increases the risk of primary spontaneous pneumothorax in men by as much as a factor of 20 in a dose-dependent manner.⁴

Pathophysiology

Although patients with primary spontaneous pneumothorax do not have clinically apparent lung disease, subpleural bullae are found in 76 to 100 percent of patients during video-assisted thoracoscopic surgery⁵⁻⁸

and in virtually all patients during thoracotomy.^{4,9-12} Subpleural bullae in the contralateral lung are found in 79 percent to 96 percent of patients with pneumothorax that is managed by sternotomy.^{9,11} Computed tomography of the chest shows ipsilateral bullae in 89 percent of patients with primary spontaneous pneumothorax, as compared with 20 percent of controls matched for age and smoking status.^{13,14} Even among nonsmokers with a history of pneumothorax, 81 percent have bullae.¹⁵

The mechanism of bulla formation remains speculative. A plausible explanation is that degradation of elastic fibers in the lung occurs, induced by the smoking-related influx of neutrophils and macrophages. This degradation causes an imbalance in the protease-antiprotease and oxidant-antioxidant systems.¹⁶⁻¹⁸ After bullae have formed, inflammation-induced obstruction of the small airways increases alveolar pressure, resulting in an air leak into the lung interstitium. The air then moves to the hilum, causing pneumomediastinum; as mediastinal pressure rises, rupture of the mediastinal parietal pleura occurs, causing pneumothorax.¹⁹ Histopathological analysis and electron microscopy of tissue obtained at surgery have not shown that there is a defect in the visceral pleura through which air escapes from bullae into the pleural space.²⁰ Most patients with pneumothorax do not have evidence of pleural effusion on standard chest radiography. The increase in pleural pressure caused by the pneumothorax inhibits the movement of interstitial liquid into the pleural space.

A large, primary spontaneous pneumothorax results in a decrease in vital capacity and an increase in the alveolar-arterial oxygen gradient, causing varying degrees of hypoxemia. Hypoxemia occurs as a result of a low ventilation-perfusion ratio and shunting, with the severity of the shunt being dependent on the size of the pneumothorax. Because the underlying lung function is normal, hypercapnia does not develop in patients with primary spontaneous pneumothorax.

Clinical Presentation

Most episodes of primary spontaneous pneumothorax occur while the patient is at rest.²¹ Virtually all patients have ipsilateral pleuritic chest pain or acute dyspnea.²² Chest pain may be minimal or severe and, at onset, has been described as "sharp" and later as a "steady ache." Symptoms usually resolve within 24 hours, even if the pneumothorax remains untreated and does not resolve.

Patients with a small pneumothorax (one involving <15 percent of the hemithorax) may have a normal physical examination. Tachycardia is the most com-

From the Division of Pulmonary and Critical Care Medicine, Allergy and Clinical Immunology, Medical University of South Carolina, Charleston. Address reprint requests to Dr. Sahn at the Division of Pulmonary and Critical Care Medicine, Allergy and Clinical Immunology, Medical University of South Carolina, 96 Jonathan Lucas St., Suite 812, P.O. Box 250623, Charleston, SC 29425, or at sahn@muscc.edu.

©2000, Massachusetts Medical Society.



TABLE 1. CLASSIFICATION OF PNEUMOTHORAX ACCORDING TO CAUSE.

Spontaneous
Primary: no clinical lung disease
Secondary: a complication of clinically apparent lung disease
Traumatic
Due to penetrating chest injury
Due to blunt chest injury
Iatrogenic
Due to transthoracic-needle aspiration
During placement of a catheter in the subclavian vein
Due to thoracentesis and pleural biopsy
Due to barotrauma

mon physical finding. In patients with a larger pneumothorax, the findings on examination may include decreased movement of the chest wall, a hyperresonant percussion note, diminished fremitus, and decreased or absent breath sounds on the affected side. Tachycardia of more than 135 beats per minute, hypotension, or cyanosis should raise the suspicion of a tension pneumothorax. The results of arterial-blood gas measurement typically indicate an increase in the alveolar-arterial oxygen gradient and acute respiratory alkalosis.

Diagnosis

The diagnosis of primary spontaneous pneumothorax is suggested by the patient's history and is confirmed by the identification of a thin, visceral pleural line (<1 mm in width) that is found to be displaced from the chest wall on a posterior-anterior chest radiograph obtained with the patient in an upright position. A radiograph obtained during expiration may help in identifying a small apical pneumothorax; however, the routine use of this type of radiography does not improve the diagnostic yield.²³

Recurrence

In a compilation of 11 studies of primary spontaneous pneumothorax in which patients were treated with observation, needle aspiration, or drainage through a chest tube, the average rate of recurrence was 30 percent, with a range of 16 to 52 percent.²⁴ Most recurrences occur within six months to two years after the initial pneumothorax,²⁵⁻²⁷ although not all studies have confirmed this interval.^{28,29} Radiographic evidence of pulmonary fibrosis, asthenic habitus, a history of smoking, and younger age have been reported to be independent risk factors for recurrence.²⁵ In contrast, computed tomographic¹³ or thoracoscopic³⁰ evidence of bullae during the evaluation of an initial spontaneous pneumothorax is not predictive of recurrence. Therefore, the presence of bullae by themselves should not form the basis of decisions regarding the prevention of recurrence.

SECONDARY SPONTANEOUS PNEUMOTHORAX

In contrast to the benign clinical course of a primary spontaneous pneumothorax, secondary spontaneous pneumothorax is a potentially life-threatening event, because patients with this condition have associated lung disease and limited cardiopulmonary reserve. The major causes of secondary spontaneous pneumothorax are listed in Table 2.

Chronic obstructive pulmonary disease and *Pneumocystis carinii* pneumonia related to infection with the human immunodeficiency virus (HIV) are the most common conditions associated with secondary pneumothorax. The probability of pneumothorax increases as chronic obstructive pulmonary disease worsens; patients with a forced expiratory volume in one second (FEV₁) of less than 1 liter or a ratio of FEV₁ to forced vital capacity (FVC) of less than 40 percent are at greatest risk¹³ (Fig. 1). Spontaneous pneumothorax develops in 2 to 6 percent of HIV-infected patients³¹ and is associated with *P. carinii* pneumonia in 80 percent of those cases.³¹⁻³³ Pneumothorax is associated with a high mortality in patients with HIV infection who have *P. carinii* pneumonia.³⁴

Pneumothorax precedes or complicates the clinical course of 25 percent of patients with Langerhans'-cell granulomatosis (eosinophilic granulomatosis).²⁵ Lymphangioliomyomatosis is a disease characterized by the proliferation of smooth muscle along lymphatic channels that affects women of reproductive age.

TABLE 2. CAUSES OF SECONDARY SPONTANEOUS PNEUMOTHORAX.*

Airway disease
Chronic obstructive pulmonary disease
Cystic fibrosis
Status asthmaticus
Infectious lung disease
<i>Pneumocystis carinii</i> pneumonia
Necrotizing pneumonias (caused by anaerobic, gram-negative bacteria or staphylococcus)
Interstitial lung disease
Sarcoidosis
Idiopathic pulmonary fibrosis
Langerhans'-cell granulomatosis
Lymphangioliomyomatosis
Tuberous sclerosis
Connective-tissue disease
Rheumatoid arthritis (causes pyopneumothorax)
Ankylosing spondylitis
Polymyositis and dermatomyositis
Scleroderma
Marfan's syndrome
Ehlers-Danlos syndrome
Cancer
Sarcoma
Lung cancer
Thoracic endometriosis (related to menses; causes catamenial pneumothorax)

*Categories and disorders are listed according to frequency of occurrence.



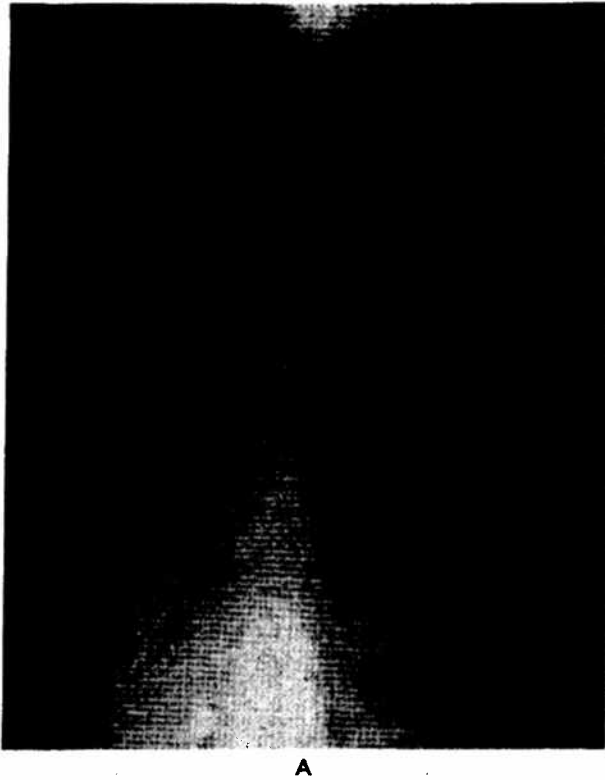

A



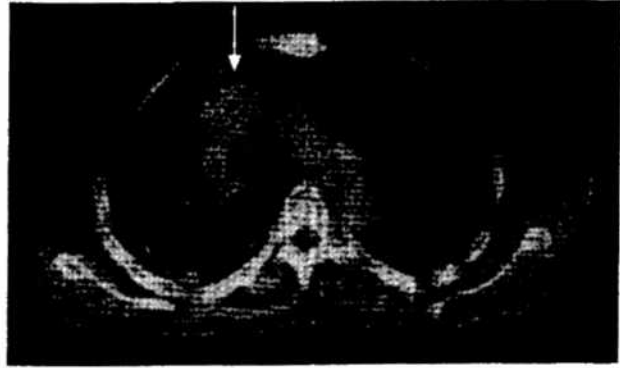

B

Figure 1. Chest Radiograph (Panel A) and Computed Tomographic (CT) Scan (Panel B) of a 75-Year-Old Man with a Secondary Spontaneous Pneumothorax Due to Chronic Obstructive Pulmonary Disease.

The patient underwent chest-tube drainage for seven days with persistence of an air leak and the pneumothorax (arrows in Panels A and B). The CT scan shows multiple bullae (arrowheads in Panel B). After transfer to our institution, he underwent video-assisted thoracoscopic surgery, with resection of apical bullae and pleurodesis by insufflation of talc. The air leak resolved and the chest tubes were removed three days after surgery.

Pneumothorax develops in up to 80 percent of patients with lymphangioliomyomatosis and may be the presenting manifestation of the disease.³⁶ Pneumothorax in patients with interstitial lung disease presents difficulties in management, because poorly compliant lungs resist reexpansion.

Pneumothorax related to menses typically occurs in women who are 30 to 40 years old and who have a history of pelvic endometriosis.³⁷ Such a catamenial pneumothorax usually affects the right lung and occurs within 72 hours after the onset of menses. Although uncommon, catamenial pneumothorax is important to recognize, because an accurate history taking can lead to earlier diagnosis, obviating unnecessary diagnostic studies and allowing initial hormonal therapy, followed by pleurodesis if hormonal therapy is not effective. Since the rate of recurrence among women receiving hormonal treatment is 50 percent at one year, pleurodesis should be recommended.³⁷

Epidemiology

The incidence of secondary spontaneous pneumothorax is similar to that of primary spontaneous pneumothorax: approximately 6.3 cases per 100,000 population per year among men and 2.0 cases per 100,000 population per year among women.¹ The peak incidence of secondary pneumothorax occurs later in life (age, 60 to 65 years) than does that of primary spontaneous pneumothorax, paralleling the peak incidence of chronic lung disease in the general population.³

The incidence of secondary spontaneous pneumothorax in patients with chronic obstructive pulmonary disease is approximately 26 per 100,000 patients with chronic obstructive pulmonary disease per year.³⁸

Pathophysiology

When alveolar pressure exceeds the pressure in the interstitium of the lung, as may occur in patients with chronic obstructive pulmonary disease and airway inflammation after coughing, air from the ruptured alveolus moves into the interstitium and backward along the bronchovascular bundle to the hilum of the ipsilateral lung, resulting in pneumomediastinum; if the rupture occurs at the hilum and air moves through the mediastinal parietal pleura into the pleural space, a pneumothorax results.¹⁹ An alternative mechanism for secondary spontaneous pneumothorax may involve air from a ruptured alveolus that moves directly into the pleural space as a result of necrosis of the lung, as occurs with *P. carinii* pneumonia.

Clinical Presentation

In patients with underlying lung disease, dyspnea is always present with pneumothorax and is usually severe, even in those with a small pneumothorax.³⁸⁻⁴⁰ Most patients also have ipsilateral chest pain.³⁸ Severe hypoxemia or hypotension can occur and be life-threatening.^{38,40,41} Symptoms do not resolve spontaneously in patients with secondary spontaneous pneumothorax. Hypercapnia often occurs, with the

partial pressure of arterial carbon dioxide often exceeding 50 mm Hg.^{27,38} The physical findings are often subtle and may be masked by the underlying lung disease, particularly in patients with chronic obstructive pulmonary disease. Pneumothorax should always be considered in a patient with chronic obstructive pulmonary disease in whom unexplained dyspnea develops, particularly in association with unilateral chest pain.

Diagnosis

Patients with bullous emphysema may have radiographic evidence of a giant bulla that may appear to be a pneumothorax. A clue to the presence of pneumothorax is a visceral pleural line that runs parallel to the chest wall; bullous lesions that abut the chest wall have a concave appearance. In patients in whom the diagnosis is not clear, computed tomography of the chest should be performed to differentiate between these two conditions, because only pneumothorax should be treated with tube thoracostomy.⁴²

Recurrence

The rates of recurrence for secondary spontaneous pneumothorax are similar to those for primary spontaneous pneumothorax, ranging from 39 percent to 47 percent.^{25,27,43}

TREATMENT

The management of pneumothorax centers on evacuating air from the pleural space and preventing recurrences. Available therapeutic options include simple observation; simple aspiration with a catheter, with immediate removal of the catheter after pleural air is evacuated; insertion of a chest tube; pleurodesis; thoracoscopy through a single insertion port into the chest; video-assisted thoracoscopic surgery; and thoracotomy. The selection of an approach depends on the size of the pneumothorax, the severity of symptoms, whether there is a persistent air leak, and whether the pneumothorax is primary or secondary.

Reexpansion of the Lung

With a small primary spontaneous pneumothorax (one involving <15 percent of the hemithorax), patients may have minimal symptoms. Supplemental oxygen accelerates by a factor of four the reabsorption of air by the pleura, which occurs at a rate of 2 percent per day in patients breathing room air.⁴⁴ Most physicians hospitalize patients with a small pneumothorax, although the treatment of healthy, young patients who are likely to comply with treatment plans may be managed at home after six hours of observation in the emergency department if such patients can obtain emergency services quickly.

Primary spontaneous pneumothoraces that are large (involving \geq 15 percent of the hemithorax) or progressive may be drained by simple aspiration with a

plastic intravenous catheter, thoracentesis catheter, or small-bore (7 to 14 French) catheter or by the insertion of a chest tube. Simple aspiration is successful in 70 percent of patients with moderate-sized primary spontaneous pneumothorax.⁴⁵ If the patient is more than 50 years old, or if more than 2.5 liters of air is aspirated, this method is likely to fail.⁴⁵ Successfully treated patients can be discharged from emergency departments with follow-up within several days if a chest radiograph obtained six hours after aspiration shows resolution of the pneumothorax and if such patients can obtain emergency services quickly. If aspiration through a catheter fails to expand the lung, the catheter can be attached to a one-way Heimlich valve or a water-seal device and used as a chest tube.

Primary spontaneous pneumothorax may also be managed with a chest tube that is left in place for one or more days. Because air leakage is usually minimal, a small-bore (7 to 14 French) chest catheter usually suffices.⁴⁶⁻⁴⁹ The catheter can be attached to a one-way Heimlich valve, which allows ambulation,^{48,50} or to a water-seal device.^{47,48} Routine application of suction (with a pressure of 20 cm of water) has not been shown to improve the outcome.⁵¹ We reserve the use of water-seal devices and suction for patients in whom Heimlich valves fail or those who have coexisting nonrespiratory conditions that reduce the ability to tolerate a recurrent pneumothorax. Drainage through a chest tube has a success rate of 90 percent for treatment of a first pneumothorax, but the rate decreases to 52 percent for treatment of a first recurrence and to 15 percent for treatment of a second recurrence.⁵² Large air leaks and pleural effusions that clog the catheter contribute to failure.⁴⁸

Secondary spontaneous pneumothorax should be managed with a chest tube (20 to 28 French) attached to a water-seal device, and patients should be hospitalized, because of the risk of respiratory compromise. Suction can be reserved for patients with ongoing air leaks and those in whom the lung fails to reexpand after drainage through a water-seal device.

Complications of chest-tube drainage include pain, pleural infection, incorrect placement of the tube, hemorrhage, and hypotension⁵³ and pulmonary edema⁵⁴ due to lung reexpansion.

Persistent Air Leaks

Persistent air leaks are more common with secondary pneumothorax than with primary pneumothorax. Seventy-five percent of air leaks in primary spontaneous pneumothorax and 61 percent of air leaks in secondary spontaneous pneumothorax resolve after 7 days of chest drainage, but 100 percent and 79 percent, respectively, resolve after 15 days. Another study reported a lower likelihood of eventual resolution of air leaks that persist for longer than two days.⁵⁵

We reassure patients with a first primary spontaneous pneumothorax, at the time the chest tube is in-

serted, that surgery is usually unnecessary. However, surgery does become a consideration if an air leak persists for four to seven days. On the seventh day of an air leak, we discuss the available surgical alternatives with the patient. Patients must consider the relative benefits and risks of a prolonged hospitalization, the possibility of a recurrence of pneumothorax at a later date without surgery, and the benefit of surgery in accelerating recovery and preventing recurrences. Most of our patients request surgical intervention after seven days of a persistent air leak.

For an initial secondary spontaneous pneumothorax, we recommend surgery for patients who are suitable candidates. It is important to prevent recurrences, regardless of the presence or absence of an air leak, because of the seriousness of this condition. Some centers, however, maintain drainage through a chest tube for two weeks before undertaking a surgical intervention.⁵⁶

Some experts recommend selecting patients with primary or secondary pneumothorax and persistent air leaks for immediate surgery according to whether or not bullae have been detected by chest computed tomographic scanning.⁵⁷ There is no evidence, however, that the appearance of the lung on computed tomography corresponds to the likelihood that an air leak will not resolve spontaneously.⁵⁸ Chemical pleurodesis with the intrapleural instillation of a sclerosing agent has a low rate of success among patients with persistent air leaks.⁵⁹

Preventing Recurrences

In the absence of a persistent air leak, decisions about the prevention of recurrences in patients with primary spontaneous pneumothorax must be individualized. We recommend interventions to prevent recurrence after the second ipsilateral pneumothorax. Some centers, however, recommend such measures for all patients with a first primary spontaneous pneumothorax.^{29,60} Patients who plan to continue activities that increase the risk that complications will result from a pneumothorax (e.g., flying or diving) should undergo preventive treatment after the first episode. We still caution against such activities, however, because of the risk of a contralateral pneumothorax.

Recent data suggest that age is an independent predictor of the risk of recurrence of primary spontaneous pneumothorax.²⁵ Since most recurrences occur within three years of the first pneumothorax and risk decreases after the age of 40 years, younger patients are at risk for a longer period and have a greater likelihood of benefiting from preventive procedures after a first pneumothorax than older patients.

Interventions to Prevent Recurrences

The instillation of sclerosing agents through chest tubes in the absence of air leaks is associated with a recurrence rate of 8 to 25 percent,^{27,29} which is higher

than the rate associated with other available methods. Thoracoscopy through a single chest port performed under direct visualization allows the resection of small apical bullae (those approximately <2 cm in diameter) and pleurodesis by mechanical pleural abrasion or insufflation of talc.^{61,62} Two grams of talc is used, in contrast with the 5 g recommended for pleurodesis of malignant pleural effusions.⁶³ The treatment of patients found at thoracoscopy to have bullae ≥ 2 cm in diameter can be switched to video-assisted thoracoscopic surgery or thoracotomy. The success rate for thoracoscopy with insufflation of talc is approximately 97 percent, with a recurrence rate of 5 to 9 percent.⁶¹ There is concern about the use of talc, however, because of reports of acute lung injury and respiratory failure.⁶⁴

Video-assisted thoracoscopic surgery with multiple chest ports allows wide visualization of the pleural space for the resection of bullae and pleurodesis (Table 3).⁶⁵⁻⁷¹ The rate of complications associated with video-assisted thoracoscopic surgery is higher among patients with secondary pneumothorax than among those with primary pneumothorax.^{65,70} A limited axillary approach that spares the thoracic muscles is used in thoracotomy for the management of pneumothorax (limited thoracotomy).⁷² Some patients with extensive bullae may still require the wider exposure provided by full thoracotomy.⁷³

There are limited data comparing the relative benefits of various interventions to prevent pneumothorax. Recurrence rates with video-assisted thoracoscopic surgery vary from 2 to 14 percent,⁶⁴⁻⁷¹ as compared with a range of 0 to 7 percent (as most often reported less than 1 percent) for limited thoracotomy.⁷⁴⁻⁷⁶ The higher rates of recurrence after video-assisted thoracoscopic surgery may result from less adequate exposure of the chest cavity than with thoracotomy for detection and resection of apical bullae.⁷⁵

Some studies,^{77,78} but not all,^{70,79} indicate that the duration of hospitalization, the need for postoperative drainage through a chest tube, and the severity of perioperative and postoperative pain are less with video-assisted thoracoscopic surgery than with limited thoracotomy, although formal analyses of cost effectiveness have not been performed.⁸⁰ Between 2 and 10 percent of patients with primary spontaneous pneumothorax and up to 29 percent of patients with secondary spontaneous pneumothorax who undergo video-assisted thoracoscopic surgery require a change to thoracotomy because of technical difficulties.^{68,80}

Patients with severe underlying lung disease may not be able to tolerate video-assisted thoracoscopic surgery, because most surgeons collapse the ipsilateral lung during the procedure. A recent report indicates, however, that patients with respiratory compromise can undergo video-assisted thoracoscopic surgery under local and epidural anesthesia without complete deflation of the lung.⁸¹

TABLE 3. TECHNIQUES USED DURING VIDEO-ASSISTED THORACOSCOPIC SURGERY.

Pleural symphysis
Insufflation of talc
Mechanical pleural abrasion
Ablation with a neodymium:yttrium-aluminum-garnet laser
Partial pleurectomy
Removal of bullae
Stapler resection
Loop ligation
Electrocoagulation
Ablation with a neodymium:yttrium-aluminum-garnet laser
Ablation with a carbon dioxide laser
Ablation with an argon laser
Wedge resection
Oversewing

The intervention used for the prevention of recurrence should depend on the available technical expertise. We prefer an approach that uses thoracoscopy through a single chest port, with patients found to have large apical bullae switched to video-assisted thoracoscopic surgery or a limited thoracotomy.

Patients with HIV Infection

Patients with the acquired immunodeficiency syndrome (AIDS) in whom pneumothorax develops have a poor prognosis because of the late stage of their HIV infection.⁸² Most patients die of AIDS-related complications within three to six months after pneumothorax develops. The therapeutic approach to pneumothorax therefore depends on the underlying prognosis. Because of the high rate of recurrence associated with chest-tube drainage alone, the instillation of a sclerosing agent through a chest tube is indicated even in the absence of an air leak.⁸³ Surgical resection of parenchymal sources of air leaks benefits patients with early HIV disease. Frequently, there is necrotic lung tissue that requires resection. After stabilization, patients with a poor underlying prognosis may do best with outpatient care with a small-bore chest catheter and Heimlich valve.⁸⁴

Future Directions

Refinements of minimally invasive procedures, such as video-assisted thoracoscopic surgery, promise further improvements in the care of patients with spontaneous pneumothorax. A better understanding of the risk factors for the recurrence of primary pneumothorax will assist physicians in the selection of patients for preventive treatment. Improved understanding of the mechanisms of action of sclerosing agents⁸⁵ should lead to the development of more effective agents and improve the effectiveness of chemical pleurodesis.

REFERENCES

- Melton LJ III, Hepper NGG, Offord KP. Incidence of spontaneous pneumothorax in Olmsted County, Minnesota: 1950 to 1974. *Am Rev Respir Dis* 1979;120:1379-82.
- Bense L, Eklund G, Wiman LG. Smoking and the increased risk of contracting spontaneous pneumothorax. *Chest* 1987;92:1009-12.
- Primrose WR. Spontaneous pneumothorax: a retrospective review of aetiology, pathogenesis and management. *Scott Med J* 1984;29:15-20.
- Gobbel WG Jr, Rhea WG Jr, Nelson IA, Daniel RA Jr. Spontaneous pneumothorax. *J Thorac Cardiovasc Surg* 1963;46:331-45.
- Nkere UU, Griffin SC, Fountain SW. Pleural abrasion: a new method of pleurodesis. *Thorax* 1991;46:596-8.
- Hazelrigg SR, Landreneau RJ, Mack M, et al. Thoracoscopic stapled resection for spontaneous pneumothorax. *J Thorac Cardiovasc Surg* 1993;105:389-93.
- Inderbitzi RG, Leiser A, Furrer M, Althaus U. Three years' experience in video-assisted thoracic surgery (VATS) for spontaneous pneumothorax. *Thorac Cardiovasc Surg* 1994;107:1410-5.
- Schramel FMH, Sutedia TG, Janssen JP, et al. Prognostic factors in patients with spontaneous pneumothorax treated with video-assisted thoracoscopy. *Diagn Ther Endosc* 1995;2:1-5.
- Baronofsky ID, Warden HG, Kaufman JL, Whately J, Hanner JM. Bilateral therapy for unilateral spontaneous pneumothorax. *J Thorac Surg* 1957;34:310-22.
- Hagen RH, Reed W, Solheim K. Spontaneous pneumothorax. *Scand J Thorac Cardiovasc Surg* 1987;21:183-5.
- Izeda M, Uno A, Yamane Y, Hagiwara N. Median sternotomy with bilateral bullous resection for unilateral spontaneous pneumothorax, with special reference to operative indications. *J Thorac Cardiovasc Surg* 1988;96:615-20.
- Donahue DM, Wright CD, Viale G, Mathisen DJ. Resection of pulmonary blebs and pleurodesis for spontaneous pneumothorax. *Chest* 1993;104:1767-9.
- Mittleher W, Friedrich M, Dismann W. Value of computer tomography in the detection of bullae and blebs in patients with primary spontaneous pneumothorax. *Respiration* 1992;59:221-7.
- Lesur O, Delorme N, Fromaget JM, Bernadac P, Polu JM. Computed tomography in the etiologic assessment of idiopathic spontaneous pneumothorax. *Chest* 1990;98:341-7.
- Bense L, Lewander R, Eklund G, Hedenstierna G, Wiman LG. Non-smoking, non-alpha 1-antitrypsin deficiency-induced emphysema in non-smokers with healed spontaneous pneumothorax, identified by computed tomography of the lungs. *Chest* 1993;103:433-8.
- Fukuda Y, Haraguchi S, Tanaka S, Yamanaka N. Pathogenesis of blebs and bullae of patients with spontaneous pneumothorax: an ultrastructural and immunohistochemical study. *Am J Respir Crit Care Med* 1994;149:Suppl:A1022. abstract.
- Wallert B, Gressier B, Marquette CH, et al. Inactivation of alpha 1-proteinase inhibitor by alveolar inflammatory cells from smoking patients with or without emphysema. *Am Rev Respir Dis* 1993;147:1537-43.
- Kondo T, Tagami S, Yoshioka A, Nishimura M, Kawakami Y. Current smoking of elderly men reduces antioxidants and alveolar macrophages. *Am J Respir Crit Care Med* 1994;149:178-82.
- Macklin MT, Macklin CC. Malignant interstitial emphysema of the lungs and mediastinum as an important occult complication in many respiratory diseases and other conditions: an interpretation of the clinical literature in the light of laboratory experiment. *Medicine (Baltimore)* 1944;23:281-358.
- Ohata M, Suzuki H. Pathogenesis of spontaneous pneumothorax: with special reference to the ultrastructure of emphysematous bullae. *Chest* 1980;77:771-6.
- Bense L, Wiman LG, Hedenstierna G. Onset of symptoms in spontaneous pneumothorax: correlation to physical activity. *Eur J Respir Dis* 1987;71:181-6.
- Seremetis MG. The management of spontaneous pneumothorax. *Chest* 1970;57:65-8.
- Bradley M, Williams C, Walshaw MJ. The value of routine expiratory chest films in the diagnosis of pneumothorax. *Arch Emerg Med* 1991;8:115-6.
- Schramel FM, Postmus PE, Vanderschueren RG. Current aspects of spontaneous pneumothorax. *Eur Respir J* 1997;10:1372-9.
- Lippert HL, Lund O, Blegvad S, Larsen HV. Independent risk factors for cumulative recurrence rate after first spontaneous pneumothorax. *Eur Respir J* 1991;4:324-31.
- British Thoracic Society Research Committee. Comparison of simple aspiration with intercostal drainage in the management of spontaneous pneumothorax. *Thorax* 1993;48:430-1. abstract.
- Light RW, O'Hara VS, Moritz TE, et al. Intrapleural tetracycline for the prevention of recurrent spontaneous pneumothorax: results of a Department of Veterans Affairs cooperative study. *JAMA* 1990;264:2224-30.

28. Ruckley CV, McCormack RJM. The management of spontaneous pneumothorax. *Thorax* 1966;21:139-44.
29. Almind M, Lange P, Viskum K. Spontaneous pneumothorax: comparison of simple drainage, talc pleurodesis, and tetracycline pleurodesis. *Thorax* 1989;44:627-30.
30. Janssen JP, Schramel FMH, Sutedia TG, Cuesta MA, Postmus PE. Videothoracoscopic appearance of first and recurrent pneumothorax. *Chest* 1995;108:330-4.
31. Byrnes TA, Brevig JK, Yeoh CB. Pneumothorax in patients with acquired immunodeficiency syndrome. *J Thorac Cardiovasc Surg* 1989;98:546-50.
32. Sepkowitz KA, Tezak EE, Gold JWM, et al. Pneumothorax in AIDS. *Ann Intern Med* 1991;114:455-9.
33. McClellan MD, Miller SB, Parsons PE, Cohn DL. Pneumothorax with *Pneumocystis carinii* pneumonia in AIDS: incidence and clinical characteristics. *Chest* 1991;100:1224-8.
34. Ingram RJ, Call S, Andrade A, White C, Wheeler D. Management and outcome of pneumothoraces in patients infected with human immunodeficiency virus. *Clin Infect Dis* 1996;23:624-7.
35. Lewis JG. Eosinophilic granuloma and its variants with special reference to lung involvement: a report of 12 patients. *QJM* 1964;33:337-59.
36. Taylor JR, Ryu J, Colby TV, Raffin TA. Lymphangioliomyomatosis: clinical course in 32 patients. *N Engl J Med* 1990;323:1254-60.
37. Joseph J, Sahn SA. Thoracic endometriosis syndrome: new observations from an analysis of 110 cases. *Am J Med* 1996;100:164-70.
38. Dines DE, Clagett OT, Payne WS. Spontaneous pneumothorax in emphysema. *Mayo Clin Proc* 1970;45:481-7.
39. Tanaka E, Itoh M, Esaki H, Isoe J, Ueno Y, Inoue R. Secondary spontaneous pneumothorax. *Ann Thorac Surg* 1993;55:372-6.
40. Shields TW, Olschlager GA. Spontaneous pneumothorax in patients 40 years of age and older. *Ann Thorac Surg* 1966;2:377-83.
41. George RB, Herbet SJ, Shames JM, Ellithorpe DB, Weill H, Ziskind MM. Pneumothorax complicating pulmonary emphysema. *JAMA* 1975;234:389-93.
42. Bourgouin P, Cousineau G, Lemire P, Hébert G. Computed tomography used to exclude pneumothorax in bullous lung disease. *J Can Assoc Radiol* 1985;36:341-2.
43. Videm V, Pillgram-Larsen J, Ellingsen O, Andersen G, Ovrum E. Spontaneous pneumothorax in chronic obstructive pulmonary disease: complications, treatment and recurrences. *Eur J Respir* 1987;7:1:365-71.
44. Northfield TC. Oxygen therapy for spontaneous pneumothorax. *BMJ* 1971;4:86-8.
45. Soulsby T. British Thoracic Society guidelines for the management of spontaneous pneumothorax: do we comply with them and do they work? *J Accid Emerg Med* 1998;15:317-21.
46. Martin T, Fontana G, Olak J, Ferguson M. Use of pleural catheter for the management of simple pneumothorax. *Chest* 1996;110:1169-72.
47. Minami H, Saka H, Senda K, et al. Small caliber catheter drainage for spontaneous pneumothorax. *Am J Med Sci* 1992;304:345-7.
48. Conces DJ Jr, Tarver RD, Gray WC, Percy EA. Treatment of pneumothoraces utilizing small caliber chest tubes. *Chest* 1988;94:55-7.
49. Casola G, vanSonnenberg E, Keightley A, Ho M, Withers C, Lee AS. Pneumothorax: radiologic treatment with small catheters. *Radiology* 1988;166:89-91.
50. Ponn RB, Silverman HJ, Federico JA. Outpatient chest tube management. *Ann Thorac Surg* 1997;64:1437-40.
51. So SY, Yu DY. Catheter drainage of spontaneous pneumothorax: suction or no suction, early or late removal? *Thorax* 1982;37:46-8.
52. Jain SK, Al-Kattan KM, Handy MG. Spontaneous pneumothorax: determinants of surgical intervention. *J Cardiovasc Surg (Torino)* 1998;39:107-11.
53. Pavlin DJ, Raghu G, Rogers TR, Cheney FW. Reexpansion hypotension: a complication of rapid evacuation of prolonged pneumothorax. *Chest* 1986;89:70-4.
54. Rosenman J, Yellin A, Simansky DA, Shiner RJ. Re-expansion pulmonary edema following spontaneous pneumothorax. *Respir Med* 1996;90:235-8.
55. Schoenberger RA, Haefeli WE, Weiss P, Ritz RE. Timing of invasive procedures in therapy for primary and secondary spontaneous pneumothorax. *Arch Surg* 1991;126:764-6.
56. Chee CB, Abisheganaden J, Yeo JK, et al. Persistent air-leak in spontaneous pneumothorax — clinical course and outcome. *Respir Med* 1998;92:757-61.
57. Kim J, Kim K, Shim YM, et al. Video-assisted thoracic surgery as a primary therapy for primary spontaneous pneumothorax: decision making by the guideline of high-resolution computed tomography. *Surg Endosc* 1998;12:1290-3.
58. Jordan KG, Kwong JS, Flint J, Muller NL. Surgically treated pneumothorax: radiologic and pathologic findings. *Chest* 1997;111:280-5.
59. Alfageme I, Moreno L, Huertas C, Vargas A, Hernandez J, Beitzegui A. Spontaneous pneumothorax: long-term results with tetracycline pleurodesis. *Chest* 1994;106:347-50.
60. Janssen JP, van Mourik J, Cuesta Valentin M, Sutedia G, Gigengack K, Postmus PE. Treatment of patients with spontaneous pneumothorax during videothoracoscopy. *Eur Respir J* 1994;7:1281-4.
61. Tichopp M, Brutsche M, Frey JG. Treatment of complicated spontaneous pneumothorax by simple talc pleurodesis under thoracoscopy and local anaesthesia. *Thorax* 1997;52:329-32.
62. Boutin C, Astoul P, Rey F, Mathur PN. Thoracoscopy in the diagnosis and treatment of spontaneous pneumothorax. *Clin Chest Med* 1995;16:497-503.
63. Milanex JR, Vargas FS, Filomeno LT, Fernandez A, Jstene A, Light RW. Intrapleural talc for the prevention of recurrent pneumothorax. *Chest* 1994;106:1162-5.
64. Campos JR, Werebe EC, Vargas FS, Jstene FB, Light RW. Respiratory failure due to insufflated talc. *Lancet* 1997;349:251-2.
65. Andres B, Lujan J, Robles R, Aguilar J, Flores B, Parrilla P. Treatment of primary and secondary spontaneous pneumothorax using videothoracoscopy. *Surg Laparosc Endosc* 1998;8:108-12.
66. Yim AP, Ho JK. One hundred consecutive cases of video-assisted thoracoscopic surgery for primary spontaneous pneumothorax. *Surg Endosc* 1995;9:332-6.
67. Bertrand PC, Regnard JR, Spaggiari L, et al. Immediate and long-term results after surgical treatment of primary spontaneous pneumothorax by VATS. *Ann Thorac Surg* 1996;61:1641-5.
68. Freixinet J, Canalis E, Rivas JJ, et al. Surgical treatment of primary spontaneous pneumothorax with video-assisted thoracic surgery. *Eur Respir J* 1997;10:409-11.
69. Mouroux J, Elkaim D, Padovani B, et al. Video-assisted thoracoscopic treatment of spontaneous pneumothorax: technique and results of one hundred cases. *J Thorac Cardiovasc Surg* 1996;112:385-91.
70. Passick B, Born C, Haussinger K, Thetter O. Efficiency of video-assisted thoracic surgery for primary and secondary spontaneous pneumothorax. *Ann Thorac Surg* 1998;65:324-7.
71. Yim AP, Liu HP. Video assisted thoracoscopic management of primary spontaneous pneumothorax. *Surg Laparosc Endosc* 1997;7:236-40.
72. Murray KD, Matheny RG, Howanitz EP, Myerowitz PD. A limited axillary thoracotomy as primary treatment for recurrent spontaneous pneumothorax. *Chest* 1993;103:137-42.
73. Kirby TJ, Ginsberg RJ. Management of the pneumothorax and barotrauma. *Clin Chest Med* 1992;13:97-112.
74. Korner H, Andersen KS, Stangland L, Ellingsen I, Engedal H. Surgical treatment of spontaneous pneumothorax by wedge resection without pleurodesis or pleuroctomy. *Eur J Cardiothorac Surg* 1996;10:656-9.
75. Florio H, Nomori H, Fuyuno G, Kobayashi R, Suezmasu K. Limited axillary thoracotomy vs video-assisted thoracoscopic surgery for spontaneous pneumothorax. *Surg Endosc* 1998;12:1155-8.
76. Crisci R, Colomi GF. Video-assisted thoracoscopic surgery versus thoracotomy for recurrent spontaneous pneumothorax: a comparison of results and costs. *Eur J Cardiothorac Surg* 1996;10:556-60.
77. Dumont P, Diemoont F, Massard G, Tournieux B, Wihlm JM, Morand G. Does a thoracoscopic approach for surgical treatment of spontaneous pneumothorax represent progress? *Eur J Cardiothorac Surg* 1997;11:27-31.
78. De Giacomo T, Rendina EA, Venuta F, Ciriaco P, Lena A, Ricci C. Video-assisted thoracoscopy in the management of recurrent spontaneous pneumothorax. *Eur J Surg* 1995;161:227-30.
79. Kim KH, Kim HK, Han JY, Kim JT, Won YS, Choi SS. Transaxillary minithoracotomy versus video-assisted thoracic surgery for spontaneous pneumothorax. *Ann Thorac Surg* 1996;61:1510-2.
80. Massard G, Thomas P, Wihlm JM. Minimally invasive management for first and recurrent pneumothorax. *Ann Thorac Surg* 1998;66:592-9.
81. Mukaida T, Andou A, Date H, Aoe M, Shimizu N. Thoracoscopic operation for secondary pneumothorax under local and epidural anesthesia in high-risk patients. *Ann Thorac Surg* 1998;65:924-6.
82. Sprak H, Keller S. Spontaneous pneumothorax in the AIDS population. *Am Surg* 1996;62:753-6.
83. Metersky ML, Colt HG, Olson LK, Shanks TG. AIDS-related spontaneous pneumothorax: risk factors and treatment. *Chest* 1995;108:946-51.
84. Trachiotis GD, Vricella LA, Alyono D, Aaron BL, Hix WR. Management of AIDS-related pneumothorax. *Ann Thorac Surg* 1996;62:1608-13.
85. Nasreen N, Hartman DL, Mohammed KA, Antony VB. Talc-induced expression of C-C and C-X-C chemokines and intercellular adhesion molecule-1 in mesothelial cells. *Am J Respir Crit Care Med* 1998;158:971-8.